

Morgagnian Cataract

Category(ies): Cataract and Lens

Contributor: [Amanda Maltry, MD](#)



59-year-old female with decreased vision secondary to Morgagnian cataract. See Related EyeRounds case:

Maltry AC, Kitzmann AS. Morgagnian cataract. EyeRounds.org. January 13, 2012; Available from <http://EyeRounds.org/cases/146-Morgagnian-Cataract.htm>.

A Morgagnian cataract is one that has crossed the state of maturity and has become "hypermature".



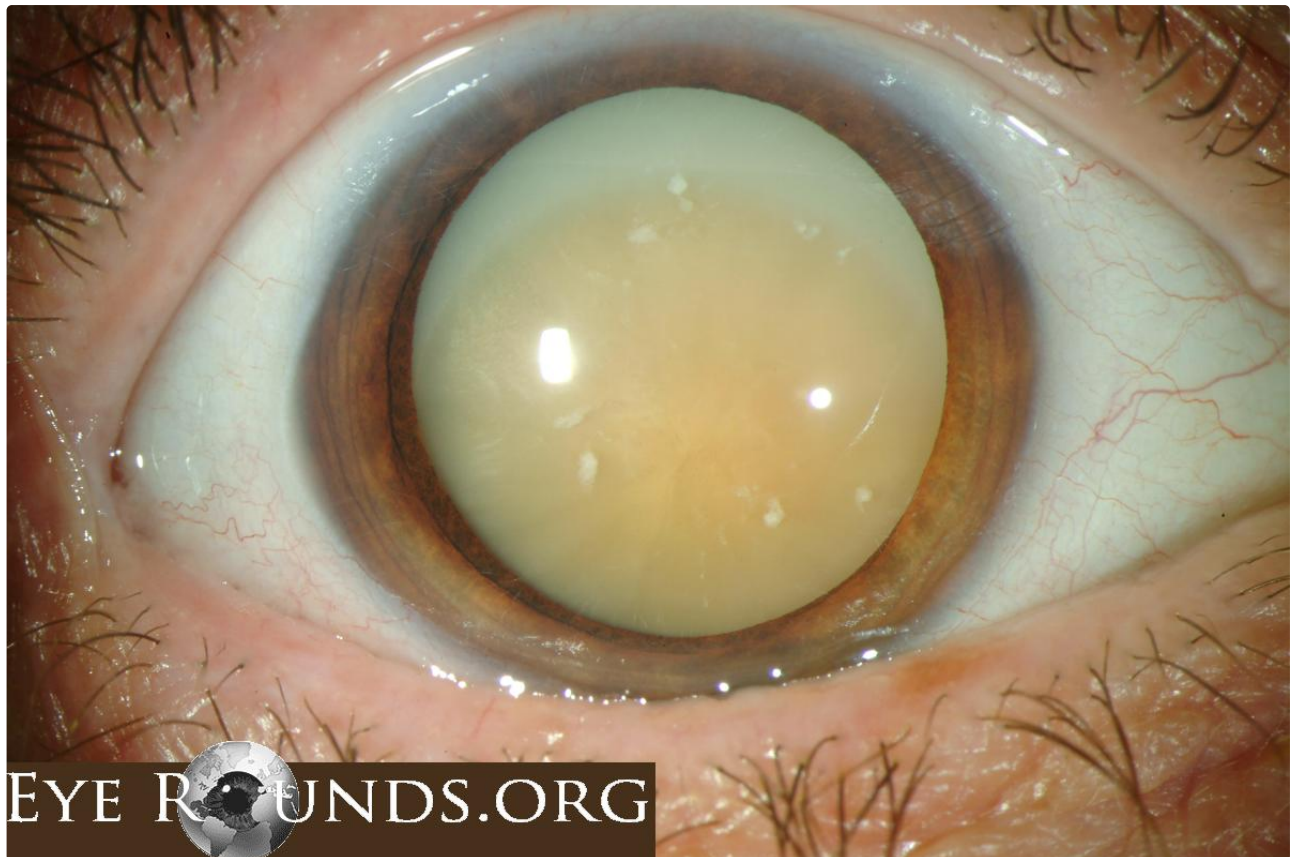

[Enlarge](#) [Download](#)





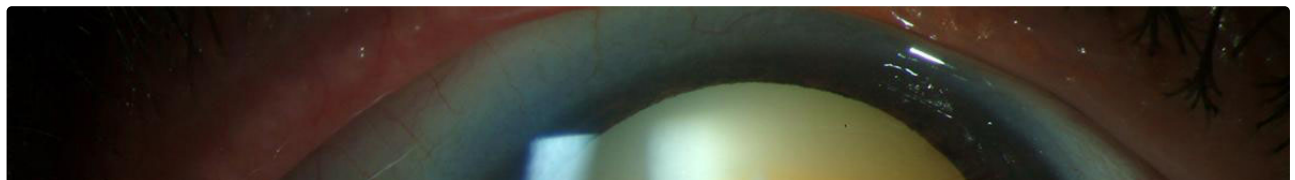

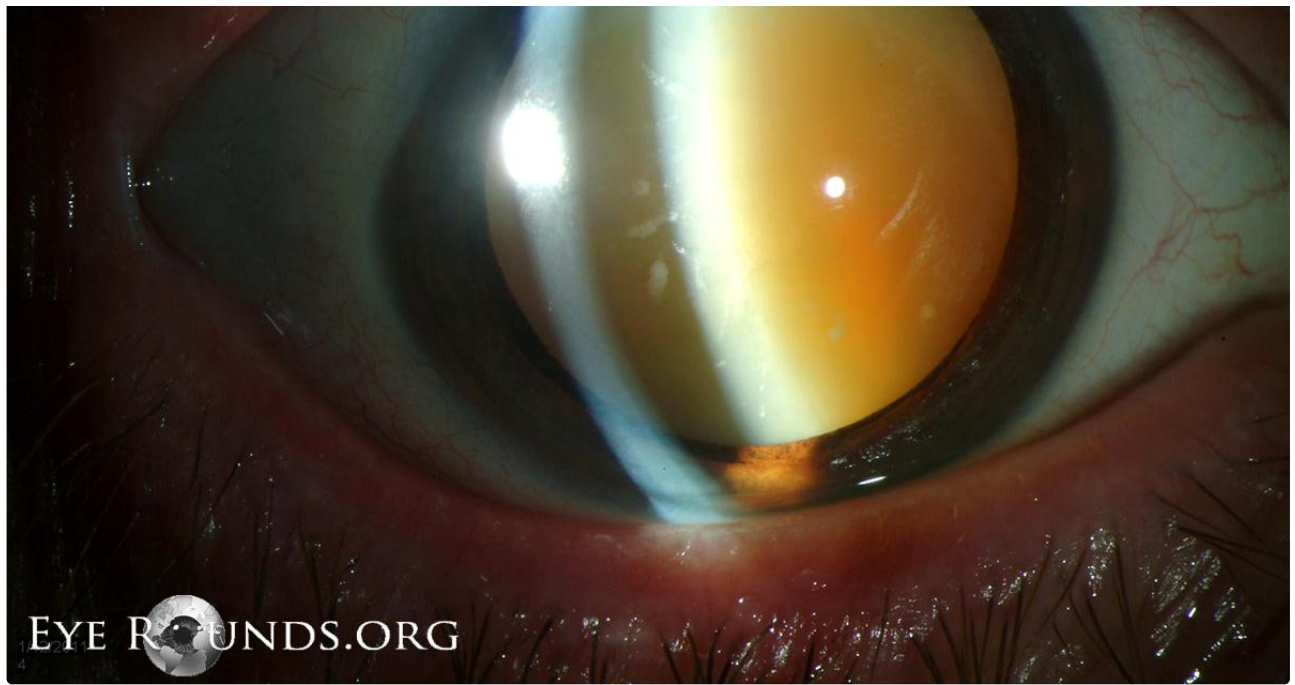

[Enlarge](#) [Download](#)

Image Permissions:



Ophthalmic Atlas Images by [EyeRounds.org](#), [The University of Iowa](#) are licensed under a [Creative Commons Attribution-NonCommercial-NoDerivs 3.0 Unported License](#).

Address

University of Iowa
Roy J. and Lucille A. Carver College
of Medicine
Department of Ophthalmology and
Visual Sciences
200 Hawkins Drive
Iowa City, IA 52242

[Support Us](#)

Legal

Copyright © 2019 The University of
Iowa. All Rights Reserved
[Report an issue with this page](#)
[Web Privacy Policy](#) |
[Nondiscrimination Statement](#)

Related Links

[Cataract Surgery for Greenhorns](#)
[EyeTransillumination](#)
[Gonioscopy.org](#)
[Iowa Glaucoma Curriculum](#)
[Iowa Wet Lab](#)
[Patient Information](#)
[Stone Rounds](#)
[The Best Hits Bookshelf](#)

EyeRounds Social Media

Follow



Receive notification of new cases,
[sign up here](#)
[Contact Us](#)
[Submit a Suggestion](#)