

Mutton Fat KP (keratoprecipitates)

Category(ies): Cornea

Contributor: [Jordan Graff, MD](#)

Though mutton fat KP can be associated with several disorders, in the case of this patient with additional edema, DM folds, and pain in an eye with a corneal graft, there is significant concern for graft rejection.



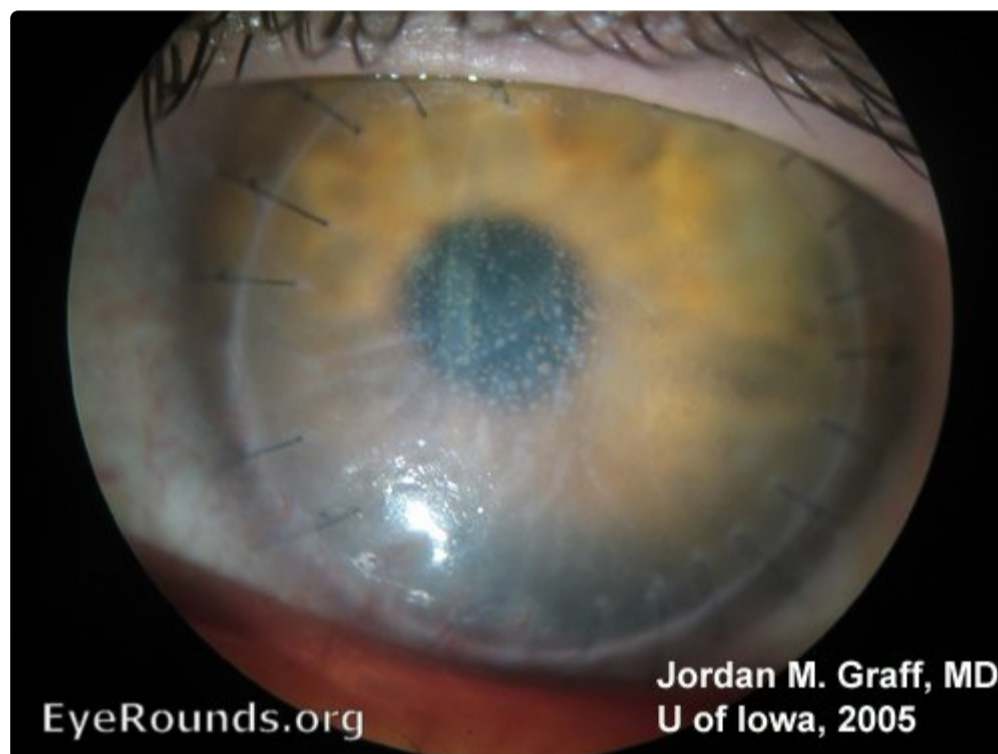

Large, fatty clumps of WBC have collected on the endothelial surface of this transplanted cornea

[Enlarge](#) [Download](#)

Image Permissions:



Ophthalmic Atlas Images by [EyeRounds.org, The University of Iowa](#) are licensed under a [Creative Commons Attribution-NonCommercial-NoDerivs 3.0 Unported License](#).

University of Iowa
Roy J. and Lucille A. Carver College of Medicine
Department of Ophthalmology and Visual Sciences
200 Hawkins Drive
Iowa City, IA 52242

[Support Us](#)

Copyright © 2019 The University of Iowa. All Rights Reserved

[Report an issue with this page](#)

[Web Privacy Policy](#) | [Nondiscrimination Statement](#)

Follow



[Receive notification of new cases, sign up here](#)

[Contact Us](#)

[Submit a Suggestion](#)