

## Epiphora from punctal ectropion

Category(ies): Oculoplastics

Contributor: [Andrew Doan, MD, PhD](#)

Epiphora\_from\_punctal\_ectropion.pdf



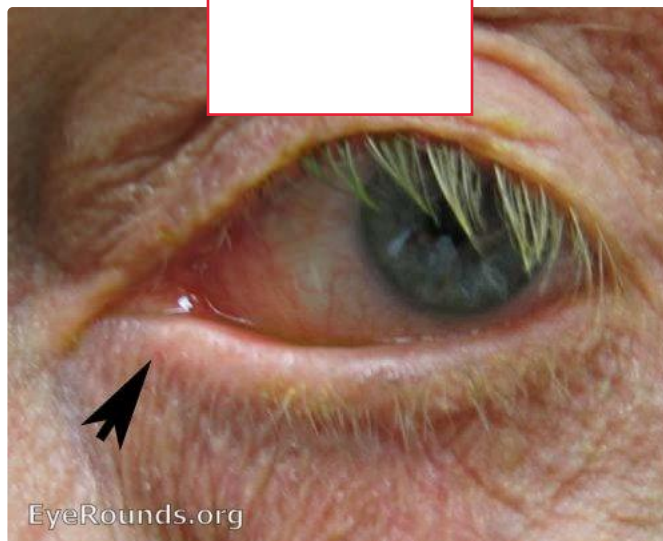

Lower lid laxity causes a vertical lower lid punctum. Normally, the punctum should be oriented towards the globe. Notice the increased tear lake.

[Enlarge](#) [Download](#)



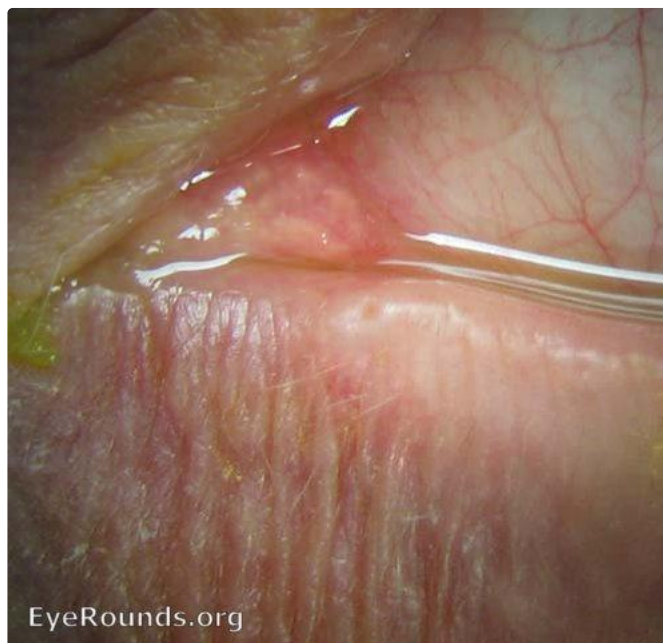

(Enlarged Version) Lower lid laxity causes a vertical lower lid punctum. Normally, the punctum should be oriented towards the globe. Notice the

increased tear lake.

 [Enlarge](#)

 [Download](#)

### Image Permissions:



Ophthalmic Atlas Images by [EyeRounds.org](#), [The University of Iowa](#) are licensed under a [Creative Commons Attribution-NonCommercial-NoDerivs 3.0 Unported License](#).

### Address

University of Iowa  
Roy J. and Lucille A. Carver College  
of Medicine  
Department of Ophthalmology and  
Visual Sciences  
200 Hawkins Drive  
Iowa City, IA 52242

[Support Us](#)

### Legal

Copyright © 2019 The University of  
Iowa. All Rights Reserved  
[Report an issue with this page](#)  
[Web Privacy Policy](#) |  
[Nondiscrimination Statement](#)

### Related Links

[Cataract Surgery for Greenhorns](#)  
[EyeTransillumination](#)  
[Gonioscopy.org](#)  
[Iowa Glaucoma Curriculum](#)  
[Iowa Wet Lab](#)  
[Patient Information](#)  
[Stone Rounds](#)  
[The Best Hits Bookshelf](#)

### EyeRounds Social Media

Follow



[Receive notification of new cases,  
sign up here](#)  
[Contact Us](#)  
[Submit a Suggestion](#)