

EyeRounds.org

Persistent Pupillary Membrane

Category(ies): Pediatrics, Cataract, Iris, Lens

Contributor: [Christopher A Kirkpatrick, MD](#)

Photographer: Cindy Montague, CRA

Persistent pupillary membrane is an embryologic remnant of the tunica vasculosa lentis, the vascular bed that surrounded the lens during fetal development. This is an atypical presentation with only one single, fine iris strand that has fibrosed to the anterior lens capsule.



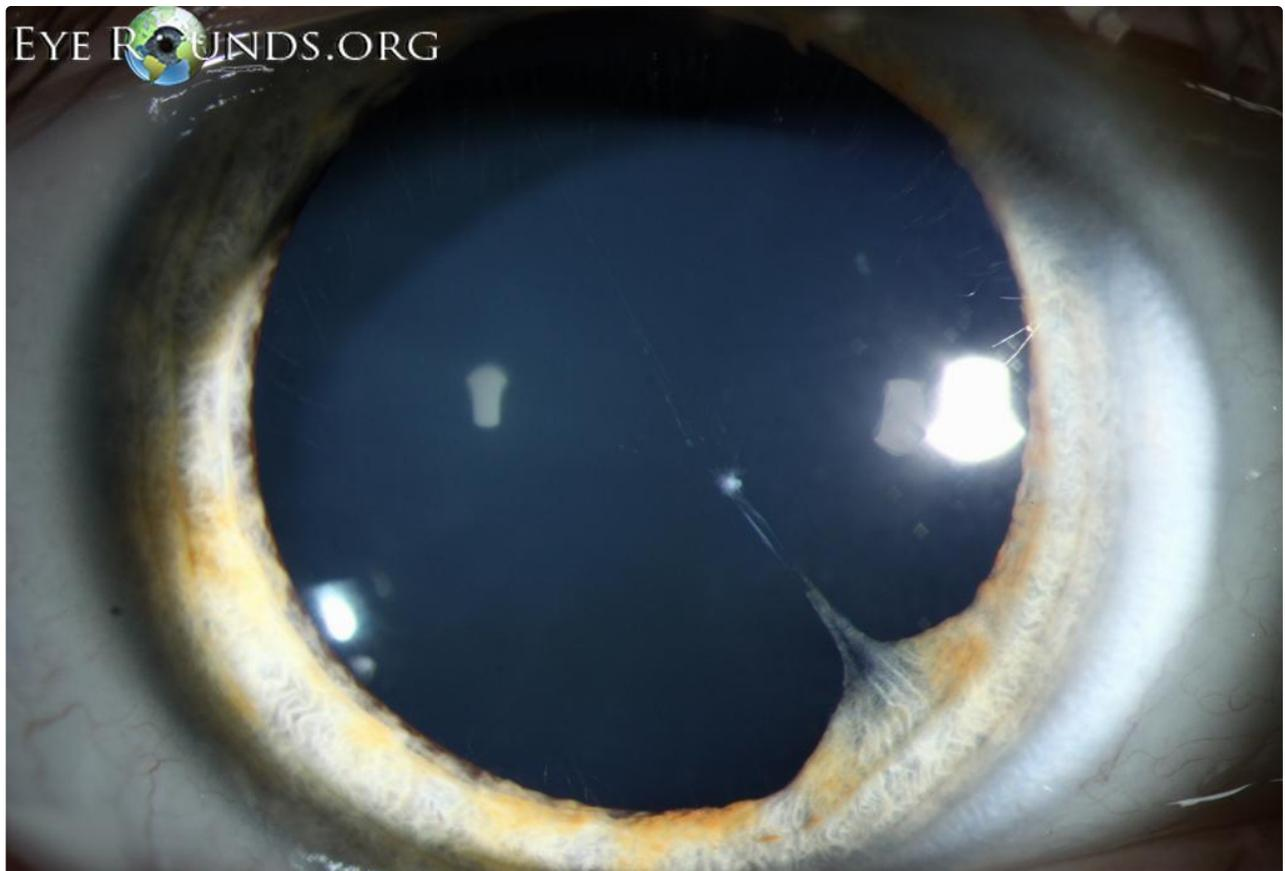

[Enlarge](#) [Download](#)

Image Permissions:



Ophthalmic Atlas Images by [EyeRounds.org, The University of Iowa](#) are licensed under a [Creative Commons Attribution-NonCommercial-NoDerivs 3.0 Unported License](#).

Related Articles



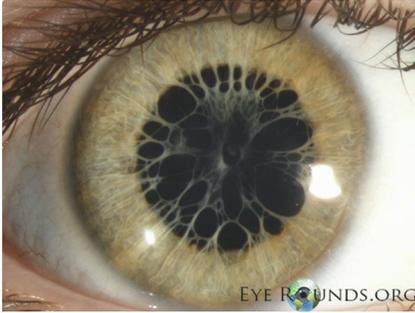

[Related Atlas Entry: Persistent pupillary membrane](#)

Address

University of Iowa
Roy J. and Lucille A. Carver College
of Medicine
Department of Ophthalmology and
Visual Sciences
200 Hawkins Drive
Iowa City, IA 52242

[Support Us](#)

Legal

Copyright © 2019 The University of
Iowa. All Rights Reserved
[Report an issue with this page](#)
[Web Privacy Policy](#) |
[Nondiscrimination Statement](#)

Related Links

[Cataract Surgery for Greenhorns](#)
[EyeTransillumination](#)
[Gonioscopy.org](#)
[Iowa Glaucoma Curriculum](#)
[Iowa Wet Lab](#)
[Patient Information](#)
[Stone Rounds](#)
[The Best Hits Bookshelf](#)

EyeRounds Social Media

Follow



Receive notification of new cases,
[sign up here](#)
[Contact Us](#)
[Submit a Suggestion](#)