# Chemical Eye Injury: A Case Report and Tutorial

# A guide to emergent management and medical therapy to promote ocular surface rehabilitation

Authors: Caroline Y. Yu MD, Ryan J. Diel MD, Lai Jiang MD, Mark A. Greiner MD

# INITIAL PRESENTATION

## **Chief Complaint**

Alkaline injury to right eye

#### History of Present Illness

52-year-old male who presented emergently after an alkali chemical injury to his eyes. A dishwasher line exploded causing industrial grade dishwasher to splash directly onto his face. He reported instant vision loss in his right eye, and severe bilateral eye pain.

When initially evaluated at an outside hospital, the reported pH was 9.0 in his right eye and 8.5 in his left eye. An open globe was ruled out and he was irrigated with 2L normal saline in both eyes during transfer.

Past Ocular History

• Refractive error, wears contacts and glasses

Past Ocular Surgery/Laser

None

Past Ocular Trauma

None

**Ocular Medications** 

None

Past Medical History

Coronary artery disease, hyperlipidemia, gout

**Medications** 

Rosuvastatin, indomethacin, omega-3 fatty acid supplement

Allergies

None

Family History No known family history of ocular disease or blindness

Social History

Tobacco: Former smoker, quit in 2013. 15-20 pack-year smoking history. Alcohol: Social Occupation: Works on home appliances

**Review of Systems** 

Negative except as stated in HPI

## OCULAR EXAMINATION

Visual Acuity without correction *(Snellen)* Right eye (OD): 20/400 Left eye (OS): 20/40

Other Visual Acuity Tests (pinhole w/o correction) OD: 20/200 OS: 20/20

Ocular Motility/Alignment OD: Full OS: Full

Intraocular Pressure (IOP): Tonopen OD: 20 OS: 24

**Pupils** 

OD: 4 mm in dark, 4 mm in light, round, no reactivity, no relative afferent pupillary defect (RAPD)

OS: 4 mm in dark, 2 mm in light, round, brisk reactivity, no RAPD

#### Confrontation visual fields: (method: count fingers)

OD: Total superior temporal, inferior temporal, superior nasal, inferior nasal deficiencies OS: Full

External OD: Normal OS: Normal

Slit Lamp Exam (see Figure 1)

- Lids/lashes:
  - OD: Diffuse upper and lower eyelid erythema and swelling (right > left)
  - OS: Diffuse upper and lower eyelid erythema and swelling
- Conjunctiva/sclera:
  - OD: Diffuse perilimbal ischemia from 10 o'clock to 1 o'clock, from 1 o'clock to 10 o'clock there is diffuse chemosis with a "gray appearance". Fornices swept without foreign bodies.
  - OS: Diffuse chemosis without perilimbal ischemia. Fornices swept without foreign bodies.
- Cornea:
  - OD: Complete epithelial defect, arc-like white stromal opacity along the superior aspect of the cornea, stroma edema, 2+ Descemet folds
  - o OS: 2+ punctate epithelial erosions, no stromal edema, no Descemet folds
- Anterior chamber:
  - OD: No flare, no cell, deep
  - OS: No flare, no cell, deep
- Iris:
  - OD: Fixed, dilated
  - OS: Normal
- Lens:
  - OD: 2+ nuclear sclerosis
  - OS: 2+ nuclear sclerosis
- Vitreous:
  - $\circ \quad \text{OD: Normal} \quad$
  - OS: Normal

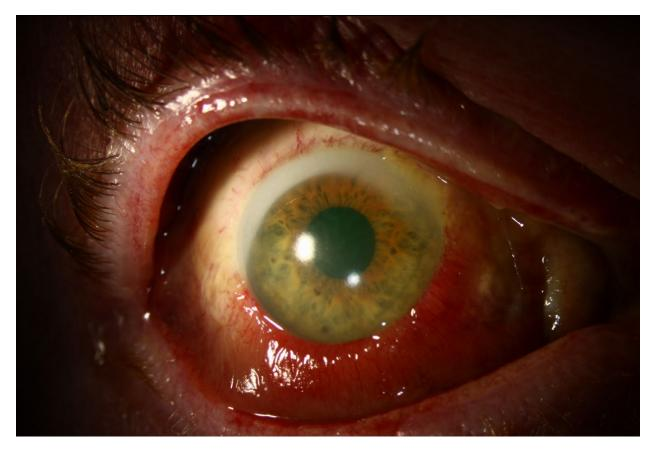

**Figure 1.** External photo of the left eye demonstrates subconjunctival hemorrhage and chemosis extending from 2:30 clockwise to 9 o'clock. Attention is drawn to a sector of limbal ischemia extending from 9 clockwise to 3 o'clock.

Dilated fundus examination (DFE)

- Vitreous: Normal bilaterally
- Disc: Normal bilaterally
- Cup-to-disc ratio: 0.3 bilaterally
- Macula: normal bilaterally
- Vessels: normal bilaterally
- Periphery: normal bilaterally

#### Additional testing

<u>CT Head without contrast:</u> Globes appeared well formed with periorbital soft tissue swelling. No acute intracranial abnormalities

B Scan Ultrasound: No evidence of retinal detachment bilaterally

**Differential Diagnosis** 

- Alkali burn (<u>http://eyerounds.org/atlas/pages/lime-burn-of-the-cornea-OS.html</u>)
- Acid burn
- Solvent injury (<u>https://webeye.ophth.uiowa.edu/eyeforum/atlas/pages/superglue-in-the-eye.html</u>)
- Traumatic corneal abrasion or epithelial defects (<u>https://eyerounds.org/tutorials/trauma.htm</u>)

# CLINICAL COURSE

In the ED, his initial pH was 9.0 in the right eye and 8.5 in the left eye. He was irrigated with an additional 9-10L of normal saline, and a final pH of 7.5 was achieved bilaterally. He was started on a regimen of topical eye drops including prednisolone acetate 1% every 2 hours, ascorbic acid 10% every 2 hours, sodium citrate 10% every 2 hours, medroxyprogesterone 1% every 2 hours, moxifloxacin 0.5% 4 times daily, erythromycin ointment every night at bedtime, and artificial tears as needed in the right eye. In addition, he was prescribed oral doxycycline 100 mg two times a day and oral vitamin C 2 gram two times a day. At his follow-up visit two days later, the intraocular pressure in his right eye was 59 mm Hg, and his visual acuity in the right eye diminished to light perception. Repeat pH was 7.5 and additional irrigation was initiated in clinic with a final pH of 7.0. Cosopt, brimonidine, and oral acetazolamide were also given in clinic and his IOP OD improved to 36 mm Hg. B-scan ultrasound was repeated and did not show any evidence of retinal detachment. He was admitted for ocular surface reconstruction with amniotic membrane graft placement and necrotic tissue removal in the OR.

In the OR, the choice was made to forgo necrotic tissue debridement due to the large amount of damaged tissue and proceed with ocular surface reconstruction with amniotic membrane and Prokera ring placement only. At his postoperative visit, his amniotic membrane was found to be loosening and was removed, but the Prokera remained intact. The patient experienced significant retrobulbar pain that was only partially relieved with proparacaine. His visual acuity in his right eye improved to hand motions, and IOP remained stable in the high 20s. Unfortunately, at his one month postoperative visit, removal of the Prokera membrane revealed severe opacification of the superior limbus, cornea edema with Descemet folds superiorly, a circular corneal opacity superonasally, total epithelial defect from limbal stem cell deficiency, dehiscence of Descemet membrane, severe cicatricial trichiasis, and new hypopyon (Figure 2). Due to his severe pain, guarded visual prognosis, and concern for a new fungal keratitis, the patient elected to proceed with enucleation one month following his initial accident.

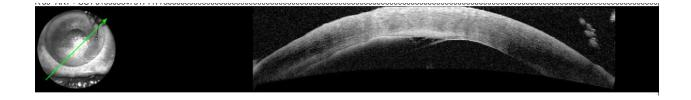

**Figure 2.** One month following ocular surface reconstruction and Prokera ring placement, there is dehiscence of Descemet membrane, corneal edema, and central opacification.

# DIAGNOSIS

#### Introduction

Chemical injuries to the eye are ophthalmic emergencies that require immediate management. Delay in care can result in deeper penetration of the chemical agent resulting in more widespread injury. Long term sequelae of chemical ocular burns include secondary glaucoma, limbal stem cell deficiency, and permanent vision loss [1].

#### Etiology/Epidemiology

Chemical ocular burns are a common cause of ocular trauma and are costly to both the patient and society at large [2]. From 2013 to 2016, 144,149 cases of chemical ocular burns were reported at emergency departments in the United States, leading to an estimated total of emergency department charges alone of approximately 26.6 million per year [3]. The Occupational Safety and Health Administration (OSHA) estimated that workplace eye injuries cost an estimated \$300 million per year when accounting for lost productivity, medical treatment, and worker compensation [4].

Unlike many other ocular pathologies, chemical ocular burns tend to occur most commonly in younger age groups. One study found that the median patient age is 32 years old but that children between the ages 1 to 2 have a relatively high incidence of chemical eye injuries among the pediatric population [3]. More than two thirds of these injuries occur in the workplace setting, although residential exposure to chemicals is also common [5]. Males constitute more than 81% of workplace related eye injuries, while children are more likely to suffer from exposure to household chemicals such as topical personal agents [3] and laundry detergent pods [6]. Nonaccidental trauma from deliberate chemical assault attacks are not uncommon, and have been reported in many countries, with the most common chemical agent involved being sulfuric acid [7,8]. Chemical facial peeling agents, such as 35% trichloroacetic acid, have also been rarely reported to cause chemical ocular burns [9]. Understanding the demographics and settings in which chemical ocular burns occur is essential to developing better prevention strategies in the future.

#### Pathophysiology

Chemical eye injuries can be divided into alkaline (pH > 7.0), acidic (pH < 7.0), and neutral etiologies. Alkali injuries are more common than acidic injuries due to their ubiquity in common industrial and household cleaning reagents.

Alkali injuries are not only more common than acidic injuries in general, they also tend to lead to more severe ocular injury [10]. Alkali agents saponify the fatty acid components of cell

membranes, which leads to rapid cell necrosis and allows for deeper penetration into the eye<sup>15</sup>. Additionally, the cation component of the alkali agent reacts with the carboxyl group of stromal collagen and glycosaminoglycans, which leads to opacification of the corneal stroma, distortion of the trabecular meshwork, and secondary spiking of intraocular pressure. Depending on the depth of penetration into the eye, other ocular structures may also be affected. Due to its rapid penetration, alkali injuries can take longer to neutralize the pH, with studies showing that anywhere from 30 minutes to 3 hours are required [11]. Of the alkali reagents, ammonia (NH<sub>3</sub>) and sodium hydroxide (NaOH), a common ingredient in lye, penetrate the most rapidly. Studies have shown that ammonia requires as little as 15 seconds to penetrate into the anterior chamber while sodium hydroxide takes about 3-5 minutes [12].

On the other hand, acidic agents are associated with milder ocular injury [10]. This is because the anion in acidic agents causes protein precipitation and denaturation in the corneal epithelium and superficial stroma, which then acts as a barrier to prevent deeper penetration of the H+ cation into the eye. The important exceptions to this are hydrofluoric acid and, to a lesser extent, sulfurous acid ( $H_2SO_3$ ), both of which can penetrate rapidly into the eye due to their small size and low molecular weight. Sulfuric acid ( $H_2SO_4$ ), the most common acidic agent implicated in chemical ocular injury, does react exothermically with water and can lead to thermal injury of the eye as well.

The last group of chemicals that can lead to chemical ocular injuries are those with neutral pH (6.0 to 8.0). The mechanism of action by which these chemicals affect the structures of the eye varies widely. For example, high dose ethanol can lead to sloughing of the superficial corneal epithelium and damage to the endothelium [13], while sulfur mustard gas has been shown to lead to loss of conjunctival goblet cells and squamous metaplasia [14]. However, on the whole, these agents tend to cause superficial damage primarily due to their relative inability to penetrate into the eye.

Other than pH, other factors to consider are temperature, volume, propensity to form precipitates, velocity of impact, and concentration of the agent, as these also affect the degree of injury and therefore the patient's long term visual prognosis [10].

#### Classification

Early grading systems were based on the clinical observation of a linear relationship between the degree of limbal ischemia and prognosis, but Thoft's classic XYZ hypothesis led to a major paradigm shift suggesting that stem cell survival is the rate limiting mechanism of recovery after every corneal injury [15].

In the absence of a method to directly assess limbal stem cell injury, Wagoner suggested that surrogate measures such as limbal ischemia can be used to estimate of the degree of stem cell loss associated with the injury [10]. Making an accurate estimate if sub-total or total stem cell loss is present is vital as this can predict progression toward sterile corneal ulceration (in the early clinical course) or progressive corneal vascularization and scarring in the late clinical course [10, 16]. These healing patterns seem to be predetermined by the extent of the initial injury and cannot be prevented by optimal medical therapy alone.

However, stem cell augmentation with temporary or permanent amniotic membrane transplantation and/or stem cell transplantation can be implemented *prior* to the onset of these untoward events.

There are a myriad of schemes for grading chemical injuries, including the Roper-Hall modification of the Hughes classification scheme (Table 1), Wagoner [10,16], and Dua (Table 2) [10, 17]. They all share the common feature of correlating prognosis with clinical findings that are reflective of the severity of limbal stem cell injury.

Grade	Prognosis	Cornea	Conjunctiva/Limbus
1	Good	Corneal epithelial damage	No limbal ischemia
11	Good	Corneal haze, iris details visible	<1/3 limbal ischemia
111	Guarded	Total epithelial loss, stromal haze, iris details obscured	1/3-1/2 limbal ischemia
IV	Poor	Cornea opaque, iris and pupil obscured	>1/2 limbal ischemia

Table 1. Roper-Hall modification of the Hughes classification scheme for chemical ocular burn

Table 2. Dua classification scheme for ocular surface burn

Grade	Prognosis	Degrees of limbal involvement (clock hours)	Degree of conjunctival involvement	Analogue scale (clock hours / %)
1	Very good	0	0%	0/0
II	Good	≤3	≤30%	0.3 to 3/1 to 29.9
III	Good	>3 to 6	>30-50%	3.1 to 6/31 to 50
IV	Good/Guarded	>6 to 9	>50-75%	6.1 to 9/51 to 75
V	Guarded/Poor	>9 to <12	>75-<100%	9.1 to 11.9/75.1 to 99.9
VI	Very poor	Total limbal involvement	100%	12/100

#### Initial Management (see figure 3)

Before any workup or in-depth examination occurs, it is critical that the patient receives immediate and copious amounts of irrigation to the affected eyes in order to neutralize the pH as quickly as possible. While there may be some advantage to using Cederroth Eye Wash [15] or amphoteric solutions such as Diphoterine [16], the most important factor is reducing time to treatment [10]. Therefore, even before the patient reaches the hospital, irrigation with water, normal saline, or other immediately available non-caustic neutral liquids should be started immediately. The eyes should be irrigated until the ocular surface pH is normalized to between 7.0 to 7.2. When checking ocular pH, it is important to wipe away excess topical anesthetics to get a more accurate measure of the pH. If the patient is unable to tolerate irrigation, a Morgan lens may be used instead. Timely first-line care, often carried out by non-ophthalmologic providers, is essential for preventing long term sequelae [2,5,10,17]. Therefore, it is important to communicate with all providers that immediate and copious irrigation must not be delayed for any reason if a chemical ocular injury is suspected.

After ocular surface pH is neutralized, it should be monitored continuously at 15 to 30 minute intervals to ensure stability. Even if the history is suggestive of unilateral injury, the pH of both eyes must be checked. Examination at that time should focus on identifying any remaining chemical particles and assessing the degree of injury. Eversion of the eyelids and sweeping of the fornices is important for identifying and removing any hidden precipitates. Lime, in particular, forms calcium soaps that can be lodged in the superior fornix and cause severe damage if not removed in a timely fashion [10]. The rest of the ophthalmic examination should include measuring visual acuity and IOP, as well as identifying the degree of conjunctival, corneal, and limbal involvement to help with classifying the extent of injury (Figure 3). Fluorescein can be used to aid in identifying epithelial defects of the cornea and conjunctiva. Examination of the posterior segment may not be possible but should be attempted, with care to use mydriatics without a vasoconstrictive effect as those may exacerbate ischemia damage.

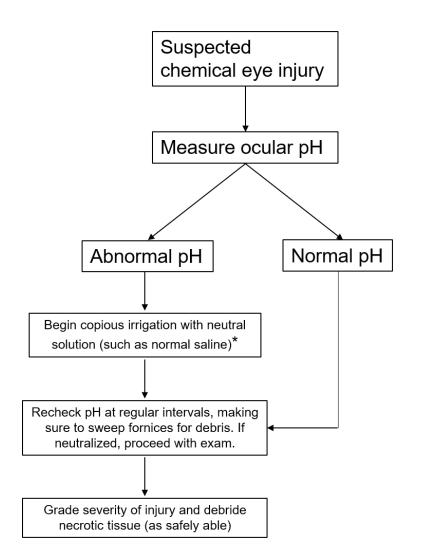

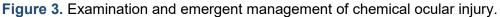

\*Before beginning irrigation, quickly examine the eye to rule out an open globe. If there is high suspicion for an open globe that would be exacerbated by irrigation, the patient may require urgent surgical exploration instead.

#### Treatment/Management

For any suspected chemical ocular injury, neutralizing surface pH via aggressive lubrication as soon as possible is universally recommended and key to promoting better patient outcomes (figure 3) [18-20]. The next steps in management focus on closing the epithelium, controlling inflammation, and supporting corneal repair [10,17]. Treatment should be based on the initial estimate of the extent of limbal stem cell injury. For injuries with *any* suspected stem cell injury we recommended aggressive medical therapy. When the evolving course of epithelial recovery suggests the potential for development of sterile corneal ulceration or progressive vascularization, surgical intervention with stem cell supportive or restorative procedures is indicated.

Closing the epithelium	Controlling inflammation	Promote Repair and prevent ulceration	Other
<ul> <li>Autologous serum drops</li> <li>Bandage contact lens</li> <li>Temporary amniotic membrane transplantation (i.e. Pro-Kera)</li> </ul>	<ul> <li>Topical corticosteroid</li> <li>Topical and/or oral citrate</li> <li>Topical medroxyproges terone</li> </ul>	<ul> <li>Oral doxycycline</li> <li>Topical and oral ascorbic acid</li> </ul>	<ul> <li>Prophylactic topical antibiotics</li> <li>Cycloplegic agents for comfort</li> <li>IOP lowering agents as needed</li> </ul>

Figure 4. Summary of nonsurgical management for chemical ocular injury

#### I. Closing the epithelium

When an absence of limbal ischemia (Roper-Hall I) suggests no limbal stem cell injury, liberal use of preservative free lubrication is usually sufficient to promote re-epithelialization. Re-epithelialization in eyes with stem cell injury (Roper-Hall II or greater) may be delayed. Full medical support, and sometimes surgical intervention, is required to facilitate expedited epithelial recovery. Patients should be followed as frequently as needed, which may be on a daily basis in severe cases. To promote epithelial closure, autologous serum drops, bandage contact lens (BCL) placement, and temporary amniotic membrane transplantation (Prokera) can be used to maximize epithelial wound repair by residual limbal stem cell populations. Serum drops include autologous serum eye drops (ASEDs), umbilical cord serum (UCS), and platelet rich plasma (PRP) [21,22]. While UCS and PRP can be more difficult to obtain and standardize, their increased concentration of factors such as epithelial growth factor (EGF), transforming growth factor-beta (TGF- $\beta$ ), insulin-like growth factor-1 (IGF-1), and vitamin A may make them more effective at promoting re-epithelialization [18,19].

In cases with profound limbal ischemia and presumptive total or severe sub-total stem loss, Tenonplasty [10,23,24] may be helpful in preventing or treating early-onset sterile ulceration. Tenonplasty can be technically difficult to perform in the acute setting given the tissue friability but may be effective in reestablishing blood supply to ischemic areas of the ocular surface, especially when persistent sterile ulceration and/or necrosis are present. Tenonplasty may be more effective when used in conjunction with ocular surface fluorescein angiography [20]. In cases with sub-total limbal ischemia, delayed re-epithelialization can be addressed with amniotic membrane transplantation and/or limbal stem cell transplantation, although surgical intervention (e.g. Tenonplasty) may be needed as noted above. It is important to stress that these procedures are additive, not replacements for the aggressive medical therapies that are essential to achieve re-epithelialization and counteract ulceration [10,16].

A temporary AMT (Prokera) is a much better choice than a bandage contact lens in the immediate care of serious injuries since it provides comfort and, unlike BCLs, facilitates the rate of epithelial recovery by augmenting the function of residual stem cells [26,27]. The absence of epithelial recovery within 21 days is suggestive of severe stem cell injury and a high risk for sterile corneal ulceration (at worst) or progressive vascularization and scarring (at best). Either way, these impending adverse events are best treated prophylactically with a preemptive limbal stem cell transplantation, preferably with adjunctive AMT [16].

#### II. Controlling inflammation

Reducing inflammation is important when treating chemical ocular injuries as collagenases and degranulating polymorphonuclear leukocytes (PMN) can slow down epithelial regeneration, and lead to persistent stromal inflammation and sterile ulceration [10]. Current therapeutic strategies for controlling inflammation include prompt debridement of any necrotic conjunctival tissue and use of anti-inflammatory medications. These include topical corticosteroids, topical citrate, topical medroxyprogesterone, and, in some cases, systemic corticosteroids [28-32] In general, strong topical corticosteroids such as difluprednate, prednisolone acetate 1% or dexamethasone 0.1% are recommended for initial treatment as they inhibit collagenase activity and have little risk of sterile ulceration in the first ten days of use [10,16]. However, corticosteroids can interfere with stromal wound repair by impairing keratinocyte migration and collagen synthesis, and therefore increase the risk of sterile ulceration if used for an extended period of time. Instead, medroxyprogesterone may be substituted for corticosteroids at 10 to 14 days [30]. Medroxyprogesterone reduces the risk of sterile corneal ulceration by strongly suppressing collagenase activity while not interfering with collagen synthesis and stromal repair [21]. Topical and systemic citrate also reduces the risk of sterile ulceration by reducing early and late repair phase PMN infiltration [22]. Systemic corticosteroids may also be considered as well if topical agents are not sufficient [23]. The literature does not recommend the use of nonsteroidal anti-inflammatory agents (NSAIDs) as these may delay corneal healing [24] and promote corneal melts in the presence of epithelial defects [25].

#### III. Promote repair and prevent ulceration

Tetracyclines and ascorbic acid have been found to decrease the risk of ulceration by reducing collagenolysis and promoting repair, respectively. In addition to its antimicrobial actions, tetracyclines reduce collagenase activity, inhibit PMN activity, suppress alpha-1-antitrypsin degradation, and scavenge reactive oxidative species [26]. Oral doxycycline is the most potent tetracycline collagenase inhibitor and is the treatment of choice based on its documented clinical and experimental efficacy [27,28]. Ascorbic acid supports stromal repair by serving as a cofactor in the formation of stable triple helix collagen molecules in the stromal matrix as well as through its antioxidant properties [29,30]. Anterior segment

and stromal ascorbic levels are reduced after stromal and anterior segment penetration of strong alkalis, respectively, but can be restored with topical and systemic supplementation [31]. Oral supplementation alone is probably sufficient in cases where topical use is not well tolerated [32].

#### IV. Long term sequelae

Chronic complications of chemical ocular injuries include limbal stem cell deficiency, visionlimiting corneal scarring, secondary glaucoma, entropion, and cicatrization of the conjunctiva with symblepharon formation [41].

<ul> <li>EPIDEMIOLOGY</li> <li>Disproportionately affects young men, with accidents occuring most frequently in the workplace setting</li> <li>Significant cost to patient quality of life and society at large</li> <li>Leads to more than 36,000 ED visits in the United States annually</li> </ul>	<ul> <li>ETIOLOGY</li> <li>Alkali chemicals most common etiology and are associated with more severe injury</li> <li>Household and workplace accidents most frequent cause, but chemical assaults also common</li> </ul>	
<ul> <li>DIAGNOSIS/EMERGENT MANAGEMENT</li> <li>Immediate and copious irrigation (at least 30 minutes) with any non caustic liquid to neutralize pH is critical</li> <li>Sweep all fornices for retained particulates (especially if lime is thought to be involved)</li> <li>Grade degree of injury using a schema such as Roper-Hall or Duaa to help prognosticate and guide treatment</li> </ul>	<ul> <li>TREATMENT/MANAGEMENT</li> <li>Prevention is key. Recommend safe storage of household chemicals to protect young children at home and use of workplace safety equipment</li> <li>Mild injury (Roper-Hall grade I)         <ul> <li>Preservative free lubricating drops and ointment</li> <li>Topical steroids</li> <li>Prophylactic antibiotics</li> <li>Cycloplegic agents for comfort</li> <li>IOP lower agents as needed</li> </ul> </li> </ul>	

**Acknowledgements:** The authors are grateful to Dr. Michael D. Wagoner for his assistance in reviewing this manuscript.

### References

- 1. Cabalag MS, Wasiak J, Syed Q, Paul E, Hall AJ, Cleland H. Early and late complications of ocular burn injuries. *J Plast Reconstr Aesthet Surg* 2015;68(3):356-361. https://PubMed.gov/25465150. DOI: 10.1016/j.bjps.2014.10.031
- 2. Kuckelkorn R, Kottek A, Schrage N, Reim M. Poor prognosis of severe chemical and thermal eye burns: the need for adequate emergency care and primary prevention. *Int Arch Occup Environ Health* 1995;67(4):281-284. <u>https://PubMed.gov/7591189</u>. DOI: 10.1007/bf00409410
- 3. Haring RS, Sheffield ID, Channa R, Canner JK, Schneider EB. Epidemiologic Trends of Chemical Ocular Burns in the United States. *JAMA Ophthalmology* 2016;134(10):1119-1124. DOI: 10.1001/jamaophthalmol.2016.2645
- 4. Administration OSaH. Eye and Face Protection. [Last rev.; accessed on March 26 2020] https://www.osha.gov/SLTC/eyefaceprotection/.
- 5. Schrage NF, Langefeld S, Zschocke J, Kuckelkorn R, Redbrake C, Reim M. Eye burns: an emergency and continuing problem. *Burns* 2000;26(8):689-699. https://PubMed.gov/11024601. DOI: 10.1016/s0305-4179(00)00044-9
- Breazzano MP, Day HR, Jr., Tanaka S, Tran U. Prospective analysis of pediatric ocular chemical burns: laundry detergent pods. *J aapos* 2018;22(6):426-428. <u>https://PubMed.gov/30342182</u>. DOI: 10.1016/j.jaapos.2018.07.349

- Morgan SJ. Chemical burns of the eye: causes and management. *The British journal of ophthalmology* 1987;71(11):854-857. <u>https://PubMed.gov/3689738</u>. DOI: 10.1136/bjo.71.11.854
- 8. Yeong EK, Chen MT, Mann R, Lin TW, Engrav LH. Facial mutilation after an assault with chemicals: 15 cases and literature review. *J Burn Care Rehabil* 1997;18(3):234-237. https://PubMed.gov/9169947. DOI: 10.1097/00004630-199705000-00010
- 9. Fung JF, Sengelmann RD, Kenneally CZ. Chemical injury to the eye from trichloroacetic Acid. *Dermatol Surg* 2002;28(7):609-610; discussion 610. https://PubMed.gov/12135518. DOI: 10.1046/j.1524-4725.2002.01305.x
- Wagoner MD. Chemical injuries of the eye: current concepts in pathophysiology and therapy. *Surv Ophthalmol* 1997;41(4):275-313. <u>https://PubMed.gov/9104767</u>. DOI: 10.1016/s0039-6257(96)00007-0
- 11. Ikeda N, Hayasaka S, Hayasaka Y, Watanabe K. Alkali Burns of the Eye: Effect of Immediate Copious Irrigation with Tap Water on Their Severity. *Ophthalmologica* 2006;220(4):225-228. DOI: 10.1159/000093075
- 12. Gérard M, Louis V, Merle H, Josset P, Menerath JM, Blomet J. [Experimental study about intra-ocular penetration of ammonia]. *J Fr Ophtalmol* 1999;22(10):1047-1053. https://PubMed.gov/10617842
- 13. Kim S-Y, Sah W-J, Lim Y-W, Hahn T-W. Twenty percent alcohol toxicity on rabbit corneal epithelial cells: electron microscopic study. *Cornea* 2002;21(4):388-392. https://PubMed.gov/11973388. DOI: 10.1097/00003226-200205000-00011
- 14. Dachir S, Gutman H, Gore A, Cohen L, Cohen M, Amir A, Horwitz V, Kadar T. Ocular Surface Changes After Sulfur Mustard Exposure in Rabbits, Monitored by Impression Cytology. *Cornea* 2017;36(8):980-987. <u>https://PubMed.gov/28582373</u>. DOI: 10.1097/ico.0000000001234
- 15. Rihawi S, Frentz M, Reim M, Schrage NF. Rinsing with isotonic saline solution for eye burns should be avoided. *Burns* 2008;34(7):1027-1032. <u>https://PubMed.gov/18485603</u>. DOI: 10.1016/j.burns.2008.01.017
- Schrage NF, Kompa S, Haller W, Langefeld S. Use of an amphoteric lavage solution for emergency treatment of eye burns. First animal type experimental clinical considerations. *Burns* 2002;28(8):782-786. <u>https://PubMed.gov/12464478</u>. DOI: 10.1016/s0305-4179(02)00194-8
- 17. Eslani M, Baradaran-Rafii A, Movahedan A, Djalilian AR. The ocular surface chemical burns. *Journal of ophthalmology* 2014;2014:196827-196827. https://PubMed.gov/25105018. DOI: 10.1155/2014/196827
- 18. Panda A, Jain M, Vanathi M, Velpandian T, Khokhar S, Dada T. Topical autologous platelet-rich plasma eyedrops for acute corneal chemical injury. *Cornea* 2012;31(9):989-993. <u>https://PubMed.gov/22759830</u>. DOI: 10.1097/ICO.0b013e3182114661
- 19. Sharma N, Goel M, Velpandian T, Titiyal JS, Tandon R, Vajpayee RB. Evaluation of Umbilical Cord Serum Therapy in Acute Ocular Chemical Burns. *Investigative Ophthalmology & Visual Science* 2011;52(2):1087-1092. DOI: 10.1167/iovs.09-4170
- Tabatabaei SA, Soleimani M, Mirshahi R, Zandian M, Ghasemi H, Hashemian MN, Ghomi Z. Selective Localized Tenonplasty for Corneal Burns Based on the Findings of Ocular Surface Fluorescein Angiography. *Cornea* 2017;36(8):1014-1017. <u>https://PubMed.gov/28679131</u>. DOI: 10.1097/ico.00000000001256
- 21. Newsome NA, Gross J. Prevention by medroxyprogesterone of perforation in the alkaliburned rabbit cornea: inhibition of collagenolytic activity. *Invest Ophthalmol Vis Sci* 1977;16(1):21-31. <u>https://PubMed.gov/188776</u>
- 22. Pfister RR, Haddox JL, Yuille-Barr D. The combined effect of citrate/ascorbate treatment in alkali-injured rabbit eyes. *Cornea* 1991;10(2):100-104. <u>https://PubMed.gov/2019118</u>. DOI: 10.1097/00003226-199103000-00002

- 23. Den S, Sotozono C, Kinoshita S, Ikeda T. Efficacy of early systemic betamethasone or cyclosporin A after corneal alkali injury via inflammatory cytokine reduction. *Acta Ophthalmol Scand* 2004;82(2):195-199. <u>https://PubMed.gov/15043540</u>. DOI: 10.1111/j.1600-0420.2004.00229.x
- 24. Iwamoto S, Koga T, Ohba M, Okuno T, Koike M, Murakami A, Matsuda A, Yokomizo T. Non-steroidal anti-inflammatory drug delays corneal wound healing by reducing production of 12-hydroxyheptadecatrienoic acid, a ligand for leukotriene B4 receptor 2. *Scientific Reports* 2017;7(1):13267. DOI: 10.1038/s41598-017-13122-8
- 25. Asai T, Nakagami T, Mochizuki M, Hata N, Tsuchiya T, Hotta Y. Three cases of corneal melting after instillation of a new nonsteroidal anti-inflammatory drug. *Cornea* 2006;25(2):224-227. <u>https://PubMed.gov/16371788</u>. DOI: 10.1097/01.ico.0000177835.93130.d4
- 26. Ralph RA. Tetracyclines and the treatment of corneal stromal ulceration: a review. *Cornea* 2000;19(3):274-277. <u>https://PubMed.gov/10832682</u>. DOI: 10.1097/00003226-200005000-00003
- Seedor JA, Perry HD, McNamara TF, Golub LM, Buxton DF, Guthrie DS. Systemic tetracycline treatment of alkali-induced corneal ulceration in rabbits. *Arch Ophthalmol* 1987;105(2):268-271. <u>https://PubMed.gov/3813962</u>. DOI: 10.1001/archopht.1987.01060020122043
- Perry HD, Hodes LW, Seedor JA, Donnenfeld ED, McNamara TF, Golub LM. Effect of doxycycline hyclate on corneal epithelial wound healing in the rabbit alkali-burn model. Preliminary observations. *Cornea* 1993;12(5):379-382. <u>https://PubMed.gov/8306657</u>. DOI: 10.1097/00003226-199309000-00002
- 29. Pfister RR, Paterson CA, Hayes SA. Topical ascorbate decreases the incidence of corneal ulceration after experimental alkali burns. *Invest Ophthalmol Vis Sci* 1978;17(10):1019-1024. <u>https://PubMed.gov/700951</u>
- 30. Kasetsuwan N, Wu FM, Hsieh F, Sanchez D, McDonnell PJ. Effect of topical ascorbic acid on free radical tissue damage and inflammatory cell influx in the cornea after excimer laser corneal surgery. *Arch Ophthalmol* 1999;117(5):649-652. https://PubMed.gov/10326963. DOI: 10.1001/archopht.117.5.649
- 31. Pfister RR, Paterson CA. Ascorbic acid in the treatment of alkali burns of the eye. *Ophthalmology* 1980;87(10):1050-1057. <u>https://PubMed.gov/7243199</u>. DOI: 10.1016/s0161-6420(80)35126-9
- 32. Bizrah M, Yusuf A, Ahmad S. Adherence to Treatment and Follow-Up in Patients with Severe Chemical Eye Burns. *Ophthalmol Ther* 2019;8(2):251-259. <u>https://PubMed.gov/30868417</u>. DOI: 10.1007/s40123-019-0173-y

#### **Suggested Citation Format**

Yu CY, Diel RJ, Jiang L, Greiner MA. *Chemical Eye Injuries: A Case Report and Tutorial*. EyeRounds.org. Month DD, YYYY. Available from http://EyeRounds.org/cases/307-chemical-eye-injury.htm